

# Chronic Diabetic Wound

University of California San Diego Medical Center– Mulder et al.

- Multiple chronic wound cases st conducted
- Example below, Diabetic foot wound after toe amputation
- Two years non healing wound
- 2 OxyBand Dressing Treatments, One Week, Wound Healed

**Before OxyBand Treatment**



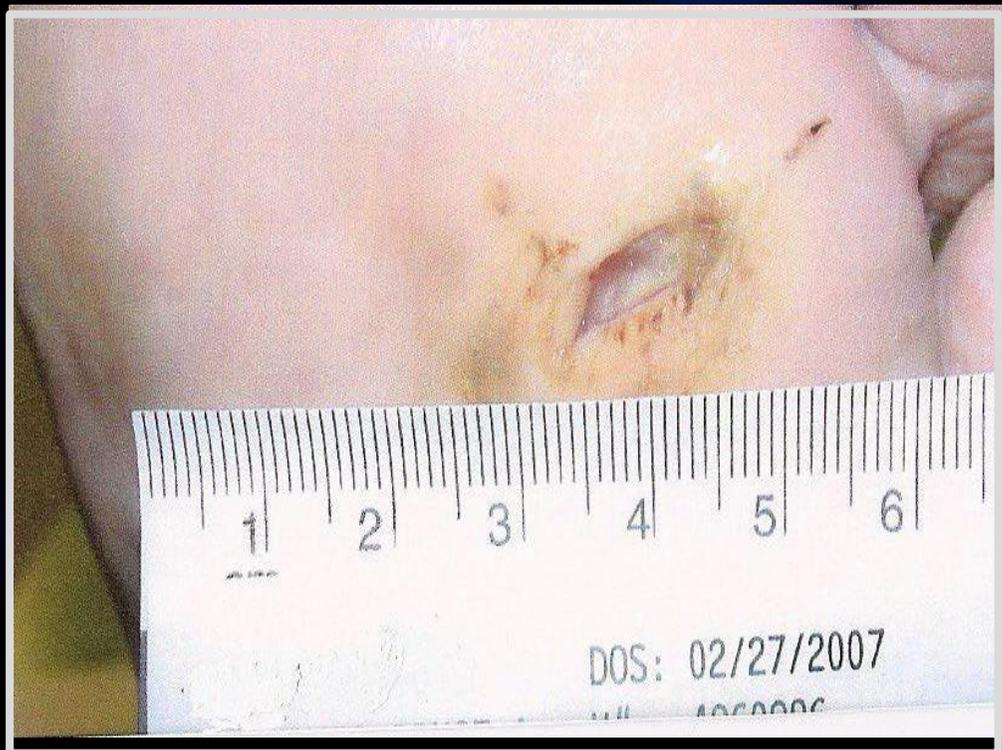

**After 1 Week of Treatment**

